

Dec. 2012
12/19/12

Ramon Valderrama, MD
30 East 60th Street Suite 901
New York, New York 10021
Tel. 212-319-1929 Fax. 212-223-3176

Patient: Aiken, Paul
Sex: Male

Age/DOB:

Physician: Shepard, MD

SOMATOSENSORY EVOKED POTENTIAL OF THE UPPER EXTREMITIES



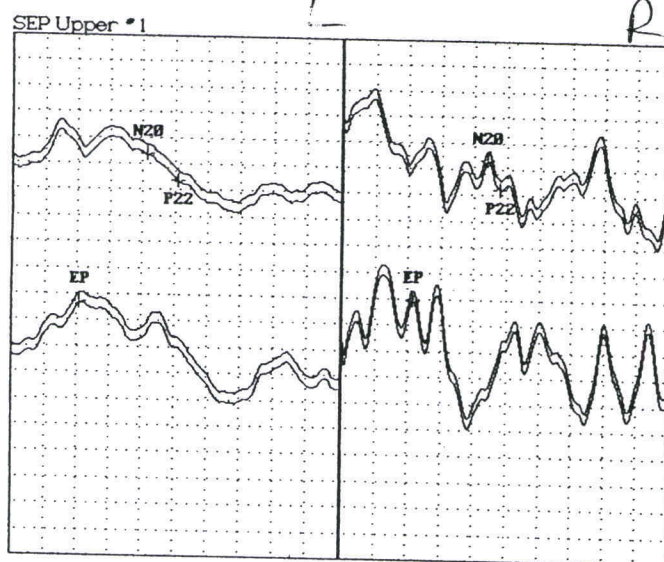

SEP Upper Report:

SEP Upper #1

Trial	EP (ms)	N20 (ms)	P22 (ms)	EP-N20 (ms)	N20-P22 (ms)	EP-N20 (μ V)
2 R	10.70	21.88	23.91	11.17	2.03	1.46
4 L	10.39	20.78	25.47	10.39	4.69	2.44
L-R	0.31	1.09	1.56	0.78	2.66	0.98

Description: Normal absolute and interpeak latencies bilaterally.
Impression: Normal study.

Ramon Valderrama, M.D.

12/19/12

Ramon Valderrama, MD
 30 East 60th Street Suite 901
 New York, New York 10021
 Tel.212-319-1929 Fax.212-223-3176

Patient: Aiken, Paul
Sex: Male

Age/DOB:

Physician: Shepard, MD

SOMATOSENSORY EVOKED POTENTIAL OF THE LOWER EXTREMITIES



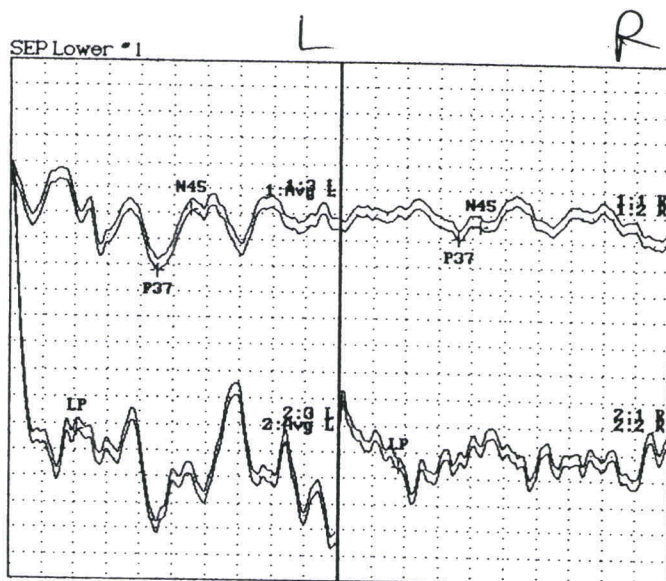

SEP Lower Report:

SEP Lower #1

Trial	LP (ms)	P37 (ms)	N45 (ms)	LP-P37 (ms)	P37-N45 (μV)
Norm	20	37	45	17	
2 R	18.13	35.63	42.34	17.50	0.69
Avg L	20.78	44.84	55.00	24.06	1.68
L-R	2.66	9.22	12.66	6.56	0.99

Description: Prolonged P37 latency on the left side.
Impression: Left central conduction defect.

Ramon Valderrama, M.D.